LOBULE HÉPATIQUE



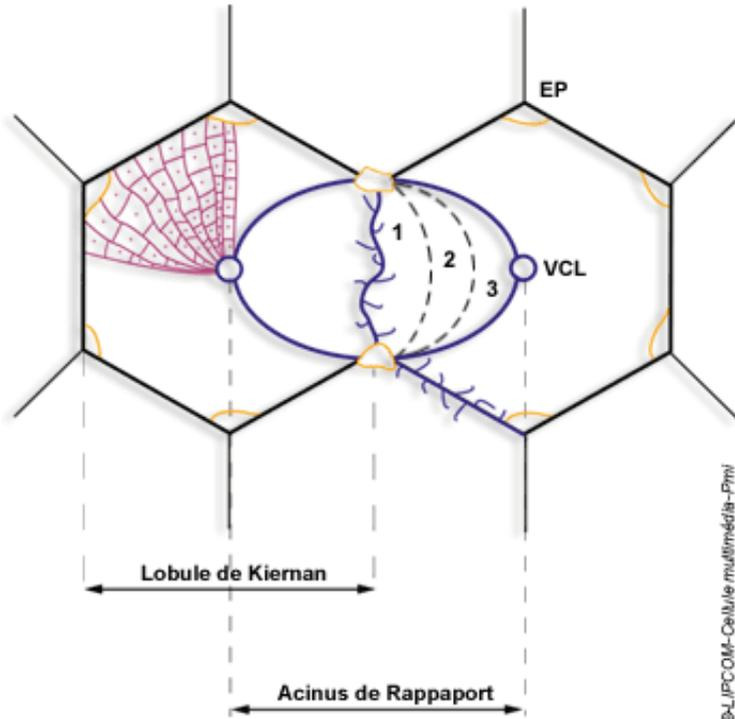

©LJPCOM-Cellule multimédia-Pmi



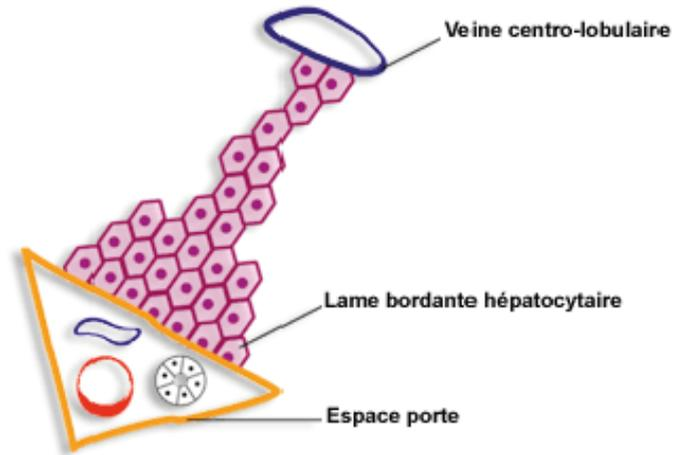

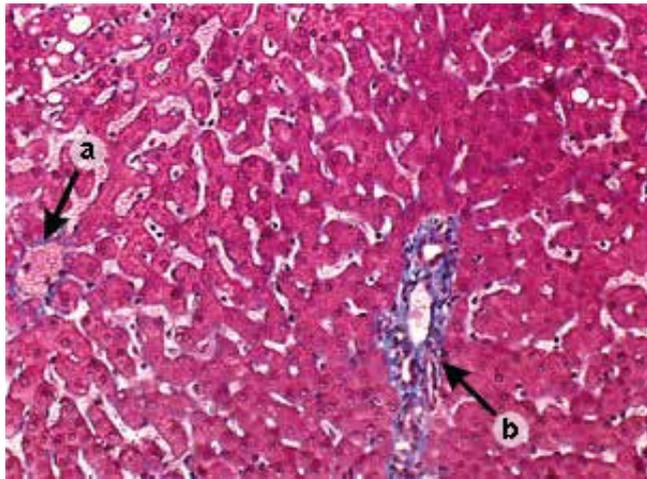

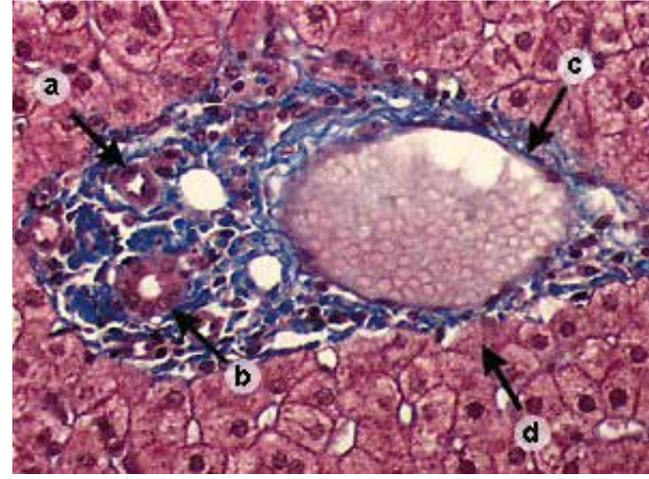

- a) Artériole hépatique
- b) Canal biliaire
- c) Veine porte
- d) Lame bordante hépatocytaire